What is the best diagnosis?

- A. Granuloma faciale
- B. Granulomatous rosacea
- C. Annular elastotic granuloma
- D. Sarcoidosis
- E. Churg-Strauss syndrome
- F. Granulomatous slack skin

Annular Elastotic Actinic Granuloma (O'brien)

Pearls



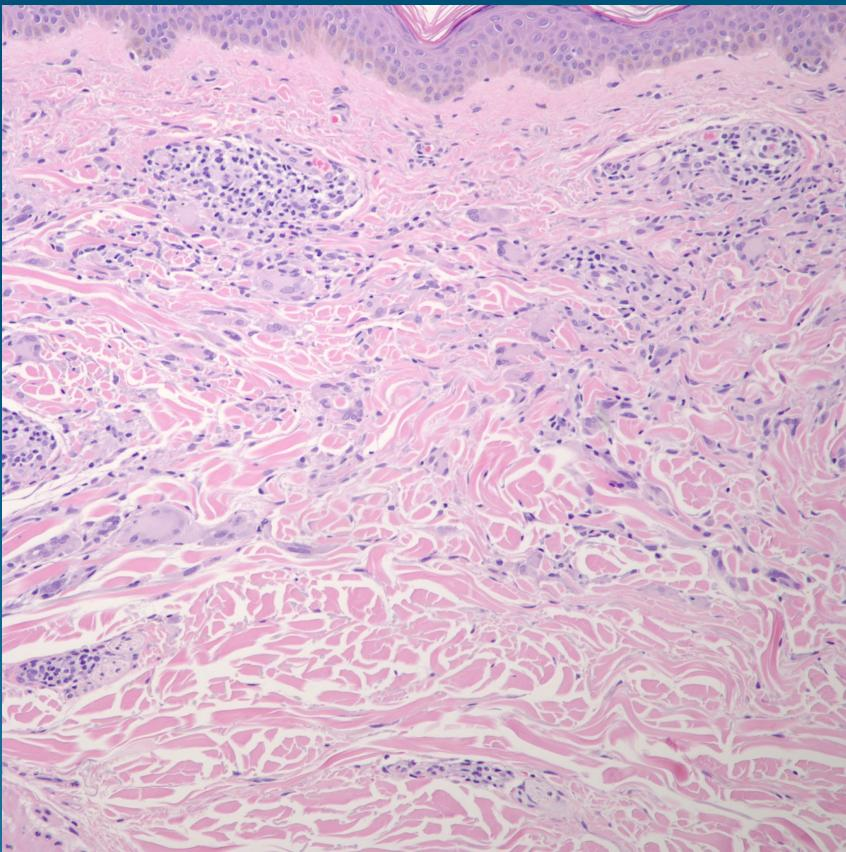

- Collection of giant cells with phagocytosis of elastic fibers
- Extensive solar elastosis
- Variable chronic inflammation